heart_ascending_aorta



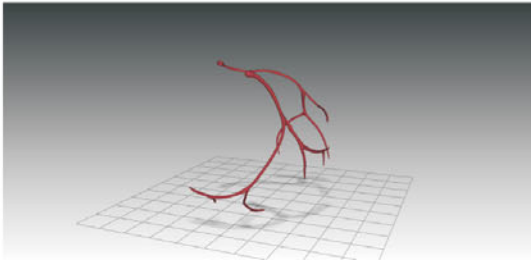

heart_coronary_arteries



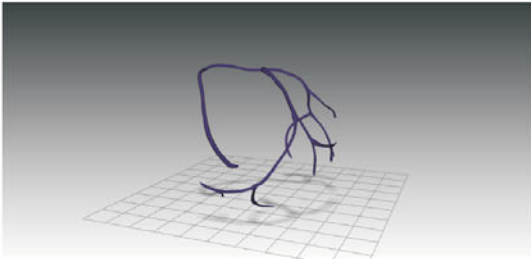

heart_coronary_veins



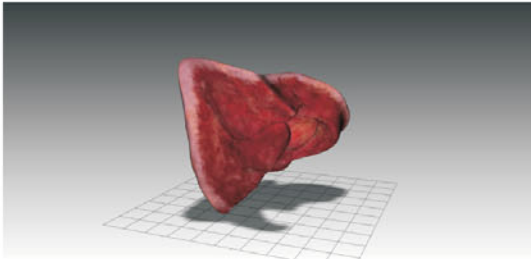

heart_L_atrium



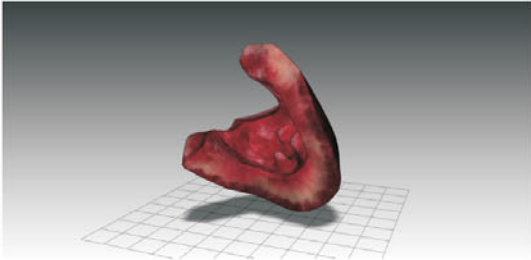

heart_L_ventricle



heart_mitral_valve



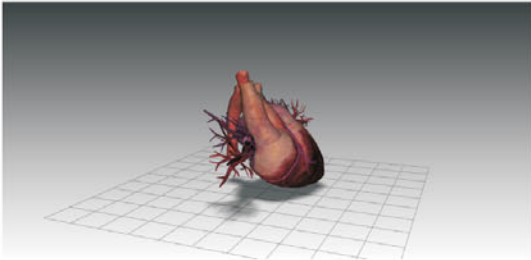

heart_parts_layers



heart_pulmonary_arteries



heart_pulmonary_trunk



heart_pulmonary_veins



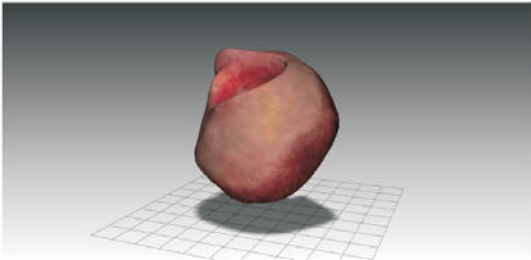

heart_R_atrium



heart_R_ventricle



heart_septum



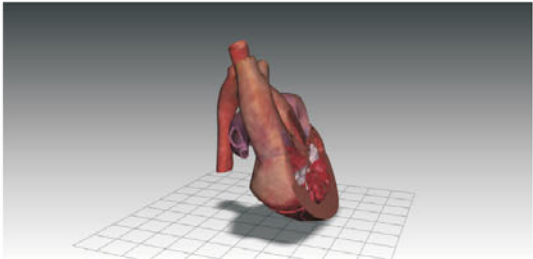

heart_sliced



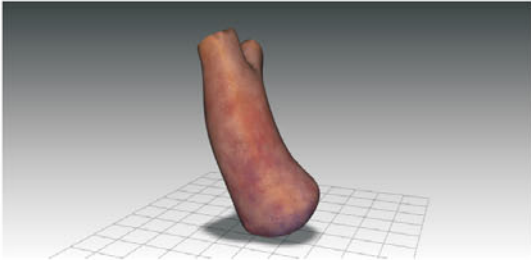

heart_superior_vena_cava



heart_tricuspid_valve



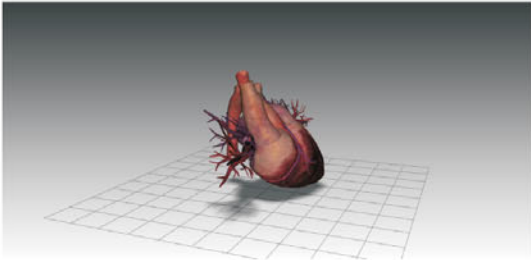

heart_unified



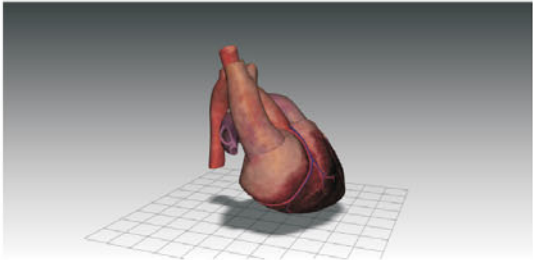

heart_unified-alt